CASE REPORT

Open Access

A novel germline mutation in hMLH1 in three Korean women with endometrial cancer in a family of Lynch syndrome: case report and literature review



Youn-Joon Jung¹, Hye Ryoun Kim², Mi Kyung Kim³ and Eun-Ju Lee^{1*}

Abstract

Background: Endometrial cancer is often the sentinel cancer in women with Lynch syndrome, among which endometrioid endometrial cancer is the most common. We found a Korean case of uterine carcinosarcoma associated with Lynch syndrome. And we reviewed 27 Korean women with endometrial cancer associated with Lynch syndrome already released in case report so far.

Case presentation: The proband, a 45-year-old Korean woman received treatment for endometrioid adenocarcinoma. Her older sister and niece were treated for endometrioid adenocarcinoma and carcinosarcoma, respectively. Family history met the Amsterdam II criteria and immunohistochemical analysis revealed a loss of *MLH1* and *PMS2*. They all harbored a previously unreported germline likely pathogenic variant in c.1367delC in *MLH1*. They underwent staging operations including total hysterectomy, bilateral salpingo-oophorectomy, pelvic/ paraaortic lymph node dissection, and washing cytology. All three women were healthy without evidence of relapse for over 4 years.

Conclusion: This report indicates a novel germline c.1367delC variant in *MLH1*, and presents a Korean case of uterine carcinosarcoma associated with Lynch syndrome. Furthermore, the c.1757_1758insC variant in *MLH1* was suggested as a founder mutation in Lynch syndrome in Korean women.

Keywords: Lynch syndrome, C.1367delC mutation, Endometrial cancer, MLH1, Korea

Introduction

Lynch syndrome, also known as hereditary nonpolyposis colorectal cancer (HNPCC), is a hereditary cancer syndrome caused by germline mutations in DNA mismatch repair (MMR) genes. This condition is associated with malignant tumors in various extra-colonic sites including the uterus, ovaries, stomach, small intestine, urothelium, biliary tract, pancreas, brain, and skin.

* Correspondence: ejlee@cau.ac.kr

¹Department of Obstetrics and Gynecology, Chung-Ang University College of Medicine, 102 Heukseok-ro, Dongjak-gu, Seoul 06973, South Korea Full list of author information is available at the end of the article



Uterine endometrial cancer is the second most common manifestation in HNPCC [1].

Tumorigenesis occurs owing to inactivating mutations in genes encoding essential proteins in the MMR pathway, which are primarily associated with the repair of replication errors. Human MMR genes including *MLH1*, *MSH2*, *MSH6*, *PMS1*, and *PMS2* are associated with this condition. In Lynch syndrome, approximately 50% of mutations occur in *MLH1*, 40% occur in *MSH2*, and 7% occur in *MSH6*.² Fewer mutations have been reported in *PMS2* [2]. However, the prevalence of MMR gene mutations in Korean women, especially in endometrial

© The Author(s). 2021 **Open Access** This article is licensed under a Creative Commons Attribution 4.0 International License, which permits use, sharing, adaptation, distribution and reproduction in any medium or format, as long as you give appropriate credit to the original author(s) and the source, provide a link to the Creative Commons licence, and indicate if changes were made. The images or other third party material in this article are included in the article's Creative Commons licence, unless indicated otherwise in a credit line to the material. If material is not included in the article's Creative Commons licence and your intended use is not permitted by statutory regulation or exceeds the permitted use, you will need to obtain permission directly from the copyright holder. To view a copy of this licence, visit http://creativecommons.org/licenses/by/4.0/. The Creative Commons Public Domain Dedication waiver (http://creativecommons.org/publicdomain/zero/1.0/) applies to the data made available in this article, unless otherwise stated in a credit line to the data.

cancer-associated Lynch syndrome, is unclear. Thus far, 20 mutations in MMR genes in 24 cases of Korean women with endometrial cancer associated with Lynch syndrome have been reported.

For effective preventive management, identification of families with Lynch syndrome is very important. Herein, we assessed a Korean family with Lynch syndrome and identified a novel germline *MLH1* variant. Moreover, this study summarizes germline variants in MMR genes in 27 Korean women with endometrial cancer associated with Lynch syndrome.

Case report

The proband marked III-7 (Fig. 1), a 45-year-old premenopausal woman and her elder sister, a 51-year-old premenopausal woman marked III-6 (Fig. 1), presented with abnormal vaginal bleeding. Pathological examination revealed endometrioid adenocarcinoma and imaging examination revealed that the disease was confined to the endometrial cavity. They underwent staging operations including total hysterectomy, bilateral salpingo-oophorectomy, pelvic/paraaortic lymph node dissection, and washing cytology. Her niece marked IV-5 (Fig. 1), a 28-year-old woman, was diagnosed with endometrial carcinoma and received 500 mg medroxyprogesterone acetate daily for 3 months to preserve fertility. However, the disease progressed and the aforementioned staging operations were performed for the niece. Histological examination revealed carcinosarcoma with lymph node metastasis. She received chemoradiation therapy with cisplatin-ifosfamide. All three women were healthy without evidence of relapse for over 4 years.

Their family history revealed a typical clustering of cancer. Five first- and second-degree relatives had also

died of colon, pancreatic, or uterine cancer and four other relatives had also developed stomach, colon, or uterine cancer (Fig. 1). Ten of her relatives were diagnosed with Lynch syndrome-associated cancers across four generations. Therefore, this family meets the Amsterdam II criteria.

Immunohistochemical analysis of MMR protein was performed in biopsy specimens of patients. MLH1 and PMS2 expression were negative in the proband shown and her niece, indicating the loss of these proteins (Fig. 2a). Furthermore, MLH1, MSH2, MSH6, and PMS2 were deficient in the proband's elder sister (Fig. 2b). To identify Lynch syndrome, MLH1 (reference sequence: NM 000249) and MSH2 (reference sequence: NM 000251) variants were evaluated using genomic DNA from peripheral blood of the proband. Polymerase chain reaction (PCR) amplification and Sanger sequencing were performed for genetic analysis (Seoul clinical laboratories, ABI veriti for PCR amplification, ABI 3500DX for Sanger sequencing). A c.1367delC variant was detected in MLH1 (Fig. 3); however, no variant was detected in MSH2. We performed genetic analyses for the MLH1 variant among the proband's relatives and III-2, III-6, IV-5, and IV-11 displayed the same MLH1 variant (Fig. 1).

Discussion

Herein, we report the case of three Korean women with endometrial malignancy from a family with Lynch syndrome. This study is the first to report the c.1367delC variant in *MLH1* in Lynch syndrome. Moreover, one of three women had uterine carcinosarcoma, which, to our knowledge, is a novel finding in relation to Lynch syndrome in Korean women.

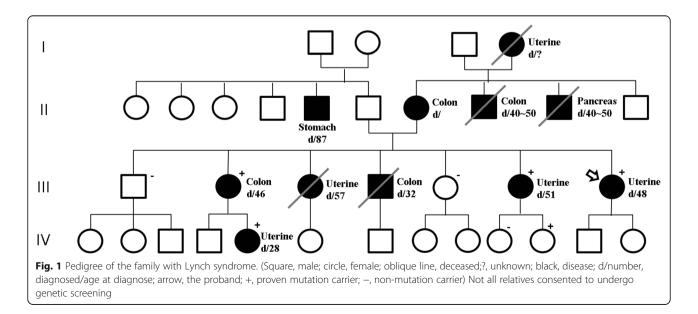

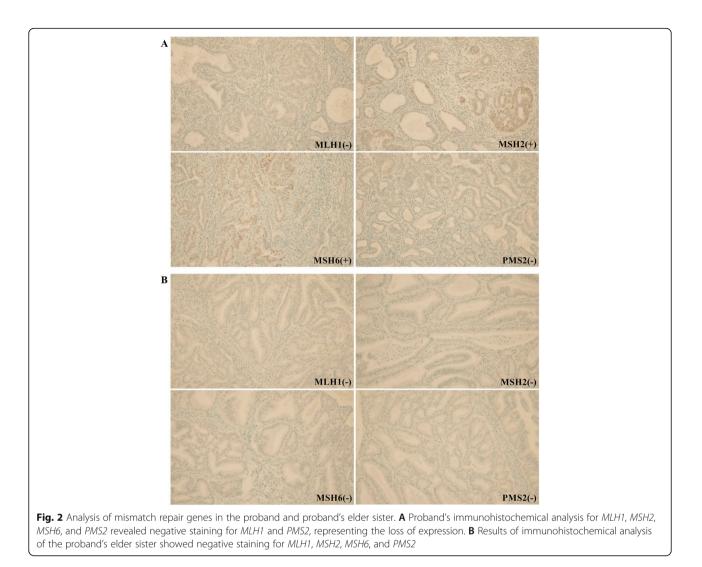

This c.1367delC variant corresponds to a likely pathogenic variant according to standards and guidelines of American College of Medical Genetics and Genomics for the interpretation of sequence variants. For the c.1367delC variant to be classified as pathogenic, further studies such as functional analysis are needed.

We reviewed literatures and summarized germline mutations in MMR genes in 27 Korean women with

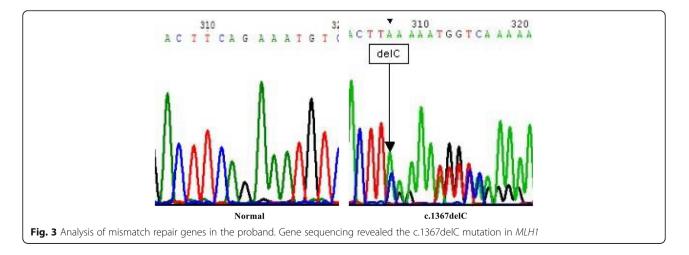

endometrial cancer associated with Lynch syndrome, including the present three cases (Table 1) [1, 3–13]. The average diagnostic age for endometrial cancer was 46.3 years. The *MLH1* mutation was the primarily harbored mutation (51.9%, n = 14), other mutations included those in *MSH2* (37.0%, n = 10) and *MSH6* (11.1%, n = 3). These

mutation rates are concurrent with those reported previously for Lynch syndrome in Caucasian individuals (n = 448) [2]. However, compared with the mutations rates for colorectal cancers associated with Lynch syndrome in 44 Korean individuals, wherein only four patients with endometrial cancers were included and

 Table 1 Germline mutation in DNA mismatch repair genes in Korean women with endometrial cancer associated with Lynch syndrome

Gene	Exon	Nucleotide changes	ageª	Amsterdam ^b	Histology ^c	Grade	FIGO stage	MSI	Loss of MMR ^d	Cancer	Reference
MLH1	11	c.1008delG	37	Yes	_	_	_	-	-	E,C	3
MLH1	12	c.1367delC	45	Yes	Endometrioid	1	IA	-	MLH1, PMS2	E	Present
MLH1	12	c.1367delC	50	Yes	Endometrioid	2	IB	-	MLH1, MSH2, MSH6, PMS2	E	Present
MLH1	12	c.1367delC	27	Yes	Carcinosarcoma	3	IA	-	MLH,1 PMS2	E	Present
MLH1	15	c.1721 T > C	33	Yes	_	-	-	-	_	E,C,L	3
MLH1	16	c.1757_1758insC	45	Yes	Endometrioid	-	-	MSI- H	MLH1	E, C	4
MLH1	16	c.1757_1758insC	56	No	_	-	-	MSS	MLH1	E	5
MLH1	16	c.1757_1758insC	35	No	-	-	-	-	-	E	6
MLH1	16	c.1780_1781insC	55	Yes	_	-	-	-	MLH1	E	7
MLH1	16	c.1780_1781insC	46	Yes	-	-	-	-	MLH1	E,C	7
MLH1	16	c.1780_1781insC	45	Yes	_	-	-	-	MLH1	E,C	7
MLH1	16	c.1878_1881del	53	No	Endometrioid	-	-	-	MLH1	E,C,S	8
MLH1	17	c.1907 T > C	38	Yes	_	-	-	-	_	E,C,Sb	1
MLH1	19	c.4484 T > A	57	No	Endometrioid	-	-	MSI- H	MLH1	E, C	4
MSH2	1	c.23C > T	55	No	Endometrioid	1	IA	MSI- H	MSH2	E	9
MSH2	5	c.882delT	42	Yes	-	-	-	-	-	E	6
MSH2	IVS5	c.942 + 2dupT(IVS5)	47	Yes	Endometrioid	-	-	MSI- H	MSH2	E, C, Cx	4
MSH2	12	c.1886A < G	40	No	-	-	-	-	-	E	6
MSH2	12	c.1886A > G	49	Yes	Endometrioid	1	IA	MSI- H	MSH2	E,C	10
MSH2	13	c.2089 T > C	44	Yes	-	-	-	MSI- H	MSH2, MSH6	E	5
MSH2	13	c.2184_2186dup	51	Yes	Dedifferentiated	3	-	MSI- H	Normal ^e	E,C	8
MSH2	15	c.2633_2634delAG	35	Yes	_	-	-	-	_	E,C	11
MSH2	7	c.2634_2634 + 1delGg	43	Yes	-	-	-	MSI- H	MLH1, MSH2	E	5
MSH2	16	c.2649 T > G	41	Yes	Endometrioid	1	-	-	-	E,C	12
MSH6	5	c.3206G > A	72	No	_	-	-	MSI- H	MSH6	E	5
MSH6	5	c.3261dupC	60	Yes	Serous	_	IA	-	MLH1	E, C	13
MSH6	9	c.3823G > A / c.3821_ 3824dupAATG	48	No	-	-	-	MSI- H	MSH2, MSH6	E	5

E endometrial cancer, C colorectal cancer, L Liver cancer, Sb small bowel cancer, S stomach cancer, Cx cervical cancer, MMR Mismatch repair, MSS microsatellite stability, MSI microsatellite instability

^aAge at diagnosis of endometrial cancer; ^bMeeting Amsterdam II criteria; ^cHistologic type of endometrial cancer; ^devaluated with immunohistochemical analysis; ^eOnly MLH1 and MLH2 were evaluated via immunohistochemical analysis and yielded positive results reported mutation rates of 70.5, 22.7, and 6.8% in *MLH1*, *MSH2*, and *MSH6*, respectively [1], the *MLH1* mutation rate is greater in colon cancer than in endometrial cancer associated with Lynch syndrome.

The c.1367delC variant in *MLH1* in this family has not been previously reported in studies published in English according to our literature survey. Herein, the two variants c.1367delC and c.1780_1781insC in *MLH1* were respectively harbored in three women belonging to the same family. The c.1757_1758insC variant in *MLH1* being the most common in the three family members (Table 1) and occurring commonly in colorectal cancer associated with Lynch syndrome (11 of 31 families) [1]. Together, the c.1757_1758insC variant in *MLH1* could be suggested to be a founder mutation in Lynch syndrome in Korean individuals rather than in individuals in other countries.

Despite the controversy regarding the dominant histologic subtype of endometrial cancer in Lynch syndrome, endometrioid adenocarcinoma is most frequent [14], and a few cases of nonendometrioid adenocarcinoma have been reported [15]. In the present literature review, histological characteristics were determined in 12 cases and three women had non-endometrioid type tumors including serous adenocarcinoma, dedifferentiated adenocarcinoma, and carcinosarcoma. This is the first report of a case of carcinosarcoma associated with Lynch syndrome in Korean women.

In conclusion, this study reports a novel likely pathogenic variant c.1367delC in *MLH1* in Lynch syndrome and the case of Korean women with uterine carcinosarcoma associated with Lynch syndrome.

Abbreviations

HNPCC: Hereditary non-polyposis colorectal cancer; MMR: Mismatch repair; PCR: Polymerase chain reaction

Acknowledgements

Not applicable.

Authors' contributions

YJ analyzed and interpreted the patient data and wrote draft of this paper. HR analyzed genetic data. MK performed the histological examination of the uterus. EJ designed and conceptualized this work and revised the draft. All authors read and approved the final manuscript.

Funding

This study was supported by the Basic Science Research Program through the National Research Foundation of Korea (NRF) funded by the Ministry of Education (2017R1D1A1B03033972).

Availability of data and materials

Data generated or analysed during this study are available from electronic medical record of Chung-Ang university hospital. But restrictions apply to the availability of these data, which were used under license for the current study, and so are not publicly available. The data are however available from the authors upon reasonable request and with permission of Chung-Ang university hospital.

Declarations

Ethics approval and consent to participate

Subjects have given their written informed consent to publish their case. This case report was approved by the Institutional Review Board of the Chung-Ang university hospital. (approval No. 1990-001-001).

Consent for publication

No competing financial interests exist.

Competing interests

The authors declare that they have no competing interests.

Author details

 ¹Department of Obstetrics and Gynecology, Chung-Ang University College of Medicine, 102 Heukseok-ro, Dongjak-gu, Seoul 06973, South Korea.
 ²Department of Laboratory Medicine, Chung-Ang University College of Medicine, 102 Heukseok-ro, Dongjak-gu, Seoul 06973, South Korea.
 ³Department of Pathology, Chung-Ang University College of Medicine, 102 Heukseok-ro, Dongjak-gu, Seoul 06973, South Korea.

Received: 11 March 2021 Accepted: 25 May 2021 Published online: 03 June 2021

References

- Shin YK, Heo SC, Shin JH, Hong SH, Ku JL, Yoo BC, et al. Germline mutations in MLH1, MSH2 and MSH6 in Korean hereditary non-polyposis colorectal cancer families. Hum Mutat. 2004;24(4):351.
- Peltomaki P, Vasen H. Mutations associated with HNPCC predisposition update of ICG-HNPC5C/INSiGHT mutation database. Dis Markers. 2004;20(4-5):269–76.
- Han HJ, Maruyama M, Baba S, Park JG, Nakamura Y. Genomic structure of human mismatch repair gene, hMLH1, and its mutation analysis in patients with hereditary non-polyposis colorectal cancer (HNPCC). Hum Mol Genet. 1995;4(2):237–42.
- Shin SH, Yu EJ, Lee YK, Song YS, Seong MW, Park SS. Characteristics of hereditary nonpolyposis colorectal cancer patients with double primary cancers in endometrium and colorectum. Obstet Gynecol Sci. 2015;58(2): 112–6.
- Yoon SN, Ku JL, Shin YK, Kim KH, Choi JS, Jang EJ, et al. Hereditary nonpolyposis colorectal cancer in endometrial cancer patients. Int J Cancer. 2008;122(5):1077–81.
- Lim MC, Seo SS, Kang S, Seong MW, Lee BY, Park SY. Hereditary nonpolyposis colorectal cancer/Lynch syndrome in Korean patients with endometrial cancer. Jpn J Clin Oncol. 2010;40(12):1121–7.
- Hwang IT. A novel germline mutation of hMLH1 in a Korean hereditary non-polyposis colorectal cancer family. Int J Oncol. 2009;34: 1313–8.
- Lee HJ, Choi MC, Jang JH, Jung SG, Park H, Joo WD, et al. Clinicopathologic characteristics of double primary endometrial and colorectal cancers in a single institution. J Obstet Gynaecol Res. 2018; 44(5):944–50.
- Heo EJ, Park JM, Lee EH, Lee HW, Kim MK. A case of Perimenopausal endometrial Cancer in a woman with MSH2 Germline mutation. J Menopausal Med. 2013;19(3):143–6.
- Lee JY, Kim HJ, Lee EH, Lee HW, Kim JW, Kim MK. One case of endometrial cancer occurrence: over 10 years after colon cancer in Lynch family. Obstet Gynecol Sci. 2013;56(6):408–11.
- Yuan Y, Han H-J, Zheng S, Park JG. Germline mutations of hMLH1 and hMSH2 genes in patients with suspected hereditary nonpolyposis colorectal cancer and sporadic early-onset colorectal cancer. Dis Colon Rectum. 1998; 41(4):434–40.
- Bae SY, Kim MK, Kim B-G. Endometrial cancer six years after colon cancer in Lynch syndrome: single institution case in Korea. Korean J Obstet Gynecol. 2012;55(11):870.
- Lee HJ, Lee MH, Choi MC, Jung SG, Joo WD, Kim TH, et al. Case report of menopausal woman diagnosed with endometrial Cancer after Colon Cancer with Germline mutation in MSH6 in Korea. J Menopausal Med. 2017; 23(1):69–73.

- Broaddus RR, Lynch HT, Chen LM, Daniels MS, Conrad P, Munsell MF, et al. Pathologic features of endometrial carcinoma associated with HNPCC: a comparison with sporadic endometrial carcinoma. Cancer. 2006;106(1):87–94.
- Clarke BA, Cooper K. Identifying Lynch syndrome in patients with endometrial carcinoma: shortcomings of morphologic and clinical schemas. Adv Anat Pathol. 2012;19(4):231–8.

Publisher's Note

Springer Nature remains neutral with regard to jurisdictional claims in published maps and institutional affiliations.

Ready to submit your research? Choose BMC and benefit from:

- fast, convenient online submission
- thorough peer review by experienced researchers in your field
- rapid publication on acceptance
- support for research data, including large and complex data types
- gold Open Access which fosters wider collaboration and increased citations
- maximum visibility for your research: over 100M website views per year

At BMC, research is always in progress.

Learn more biomedcentral.com/submissions

